



M EL HAJJAM - P LACOMBE

Homme de 27 ans

Douleur thoracique gauche brutale

Etat de choc...

Admis aux urgences







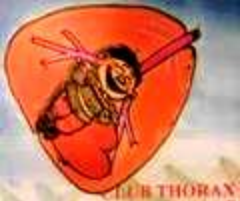

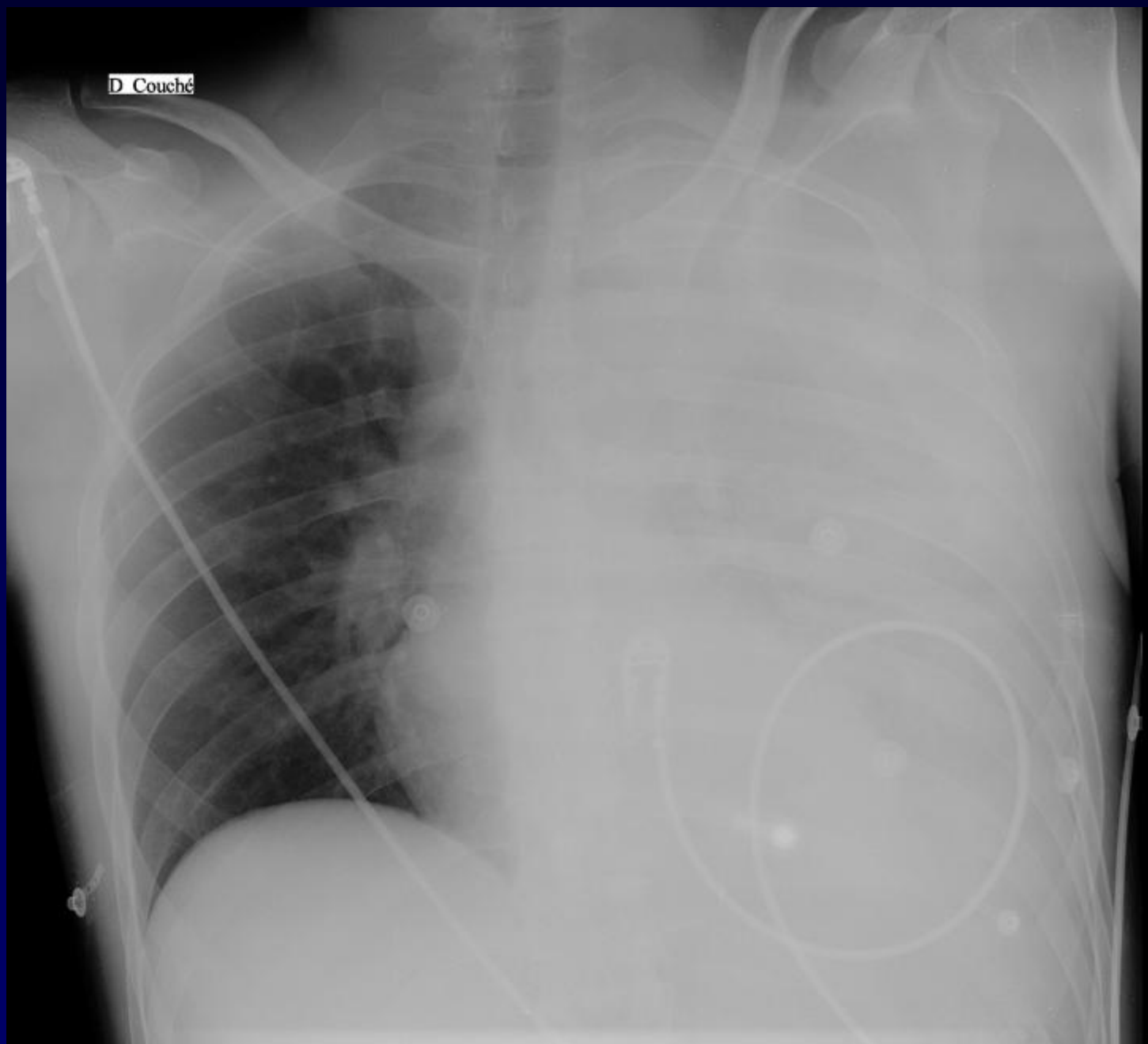

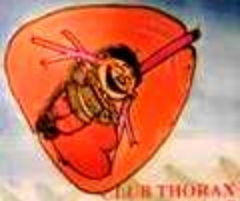

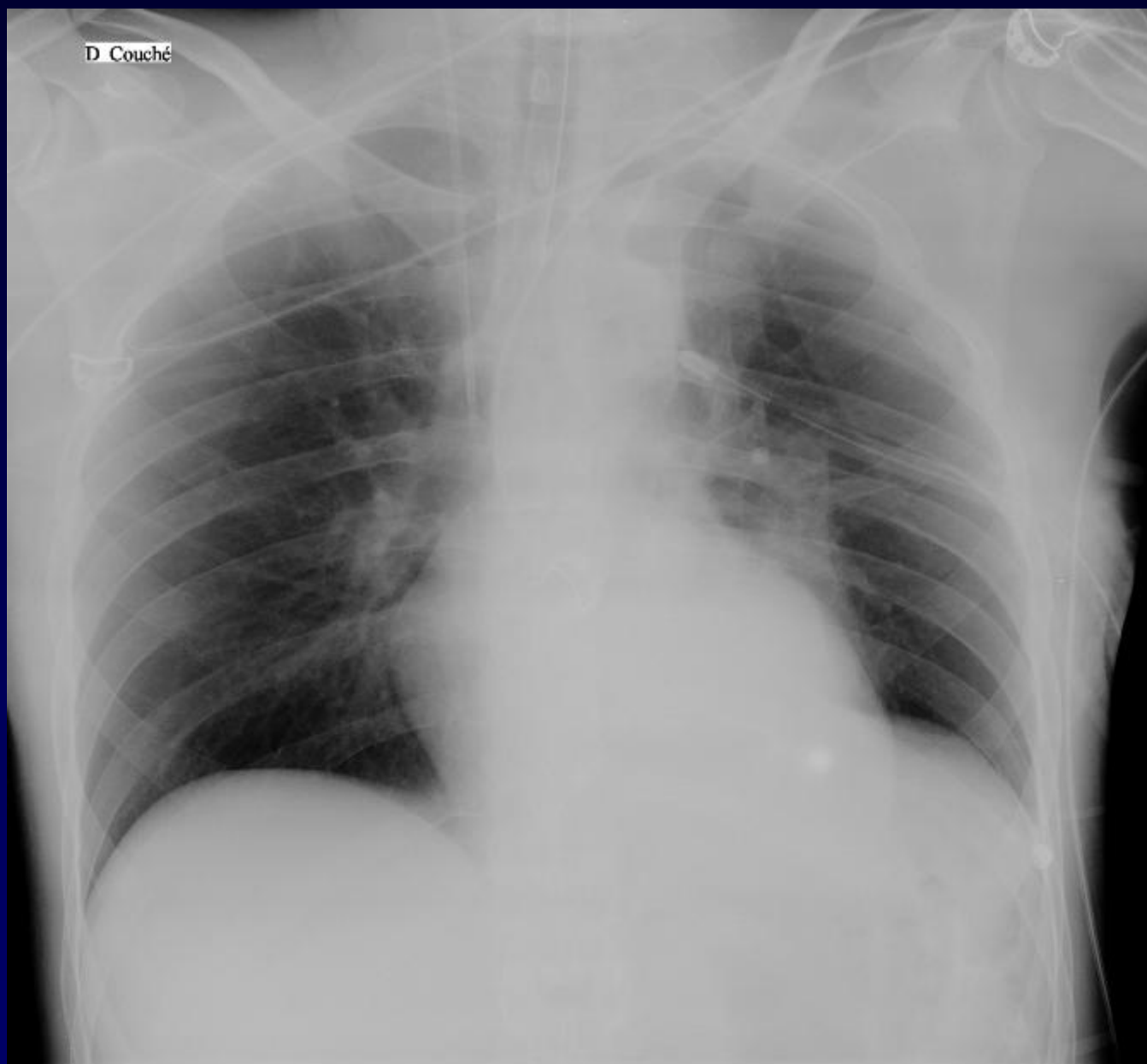

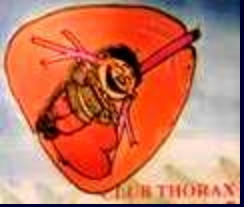

Diagnostic ?



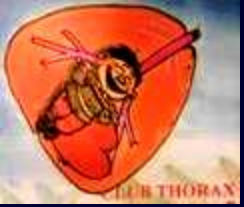

Diagnostic

**Hémothorax gauche drainé
Evacuation de 1500 cc de sang**



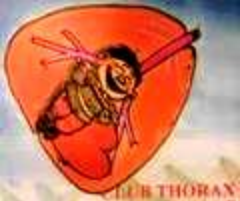

TDM







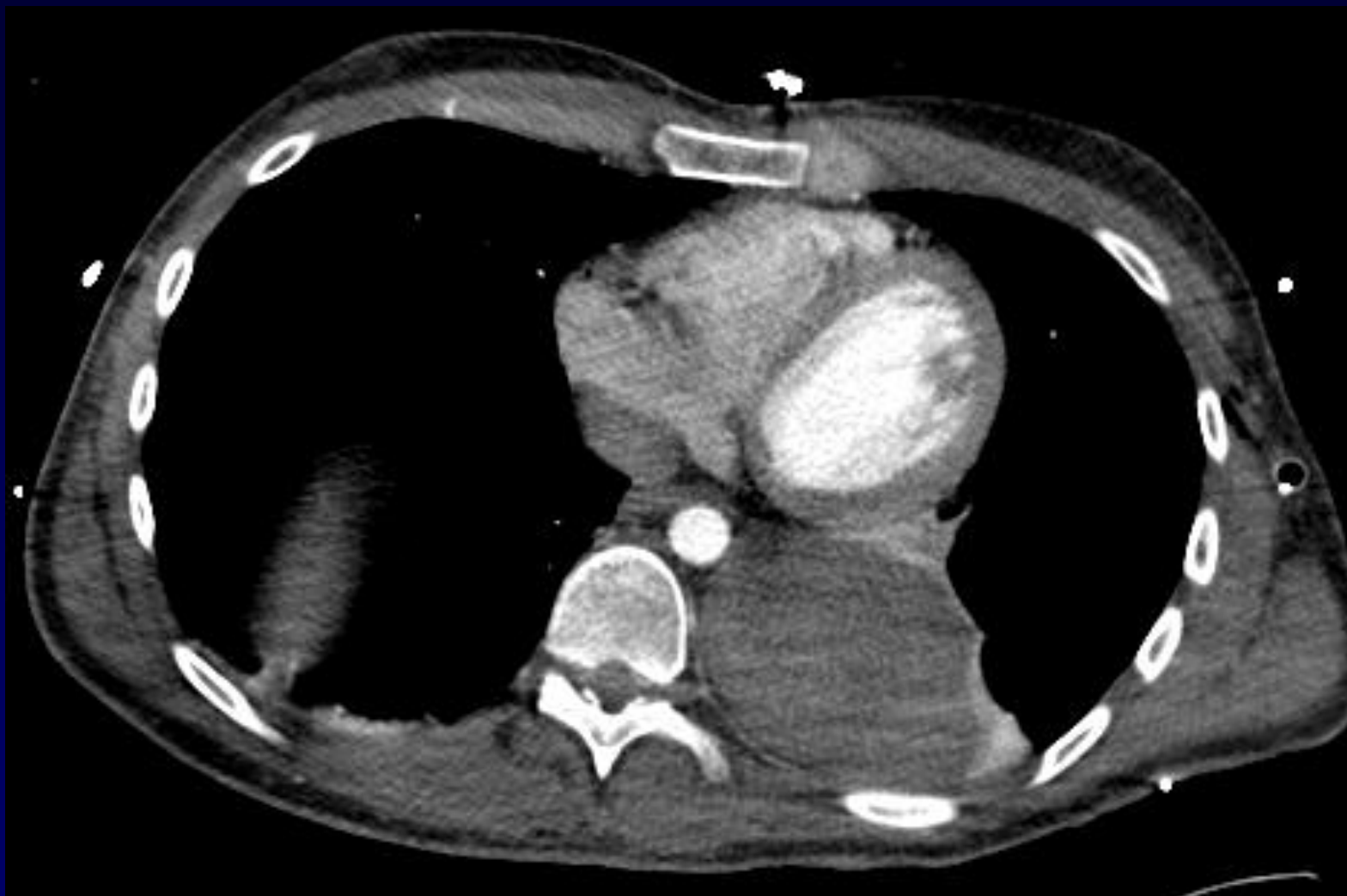

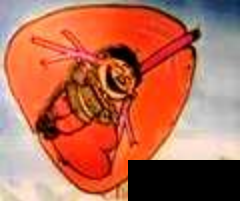

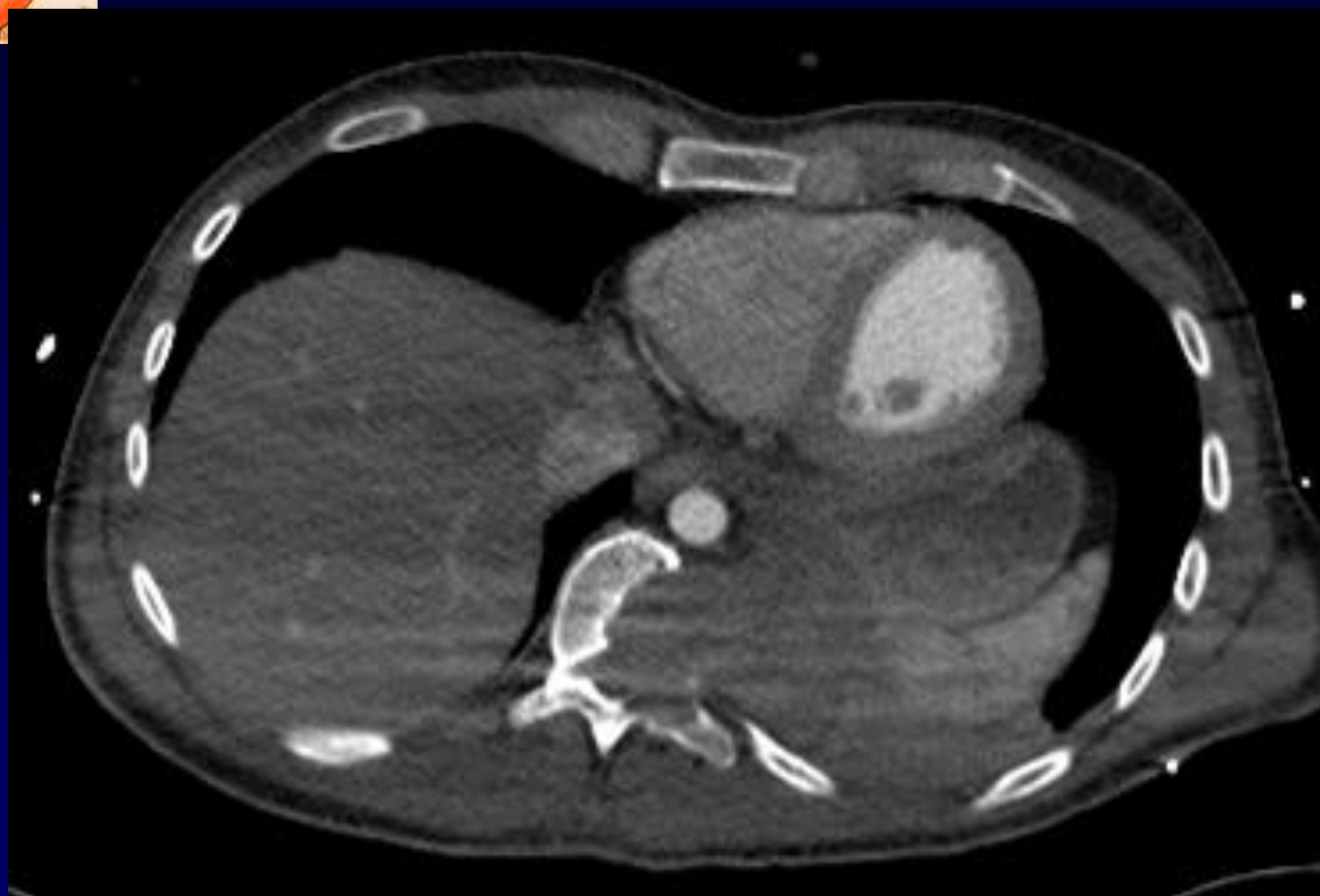

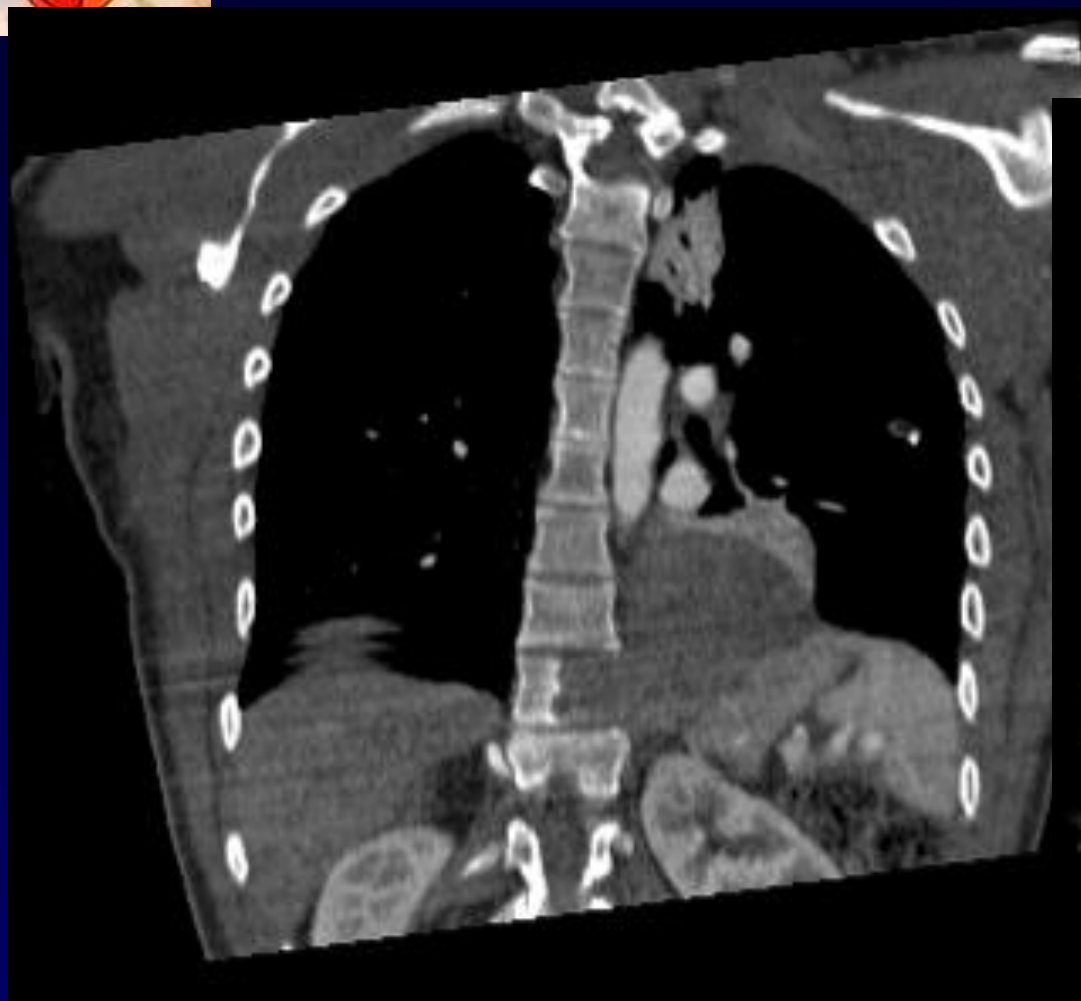

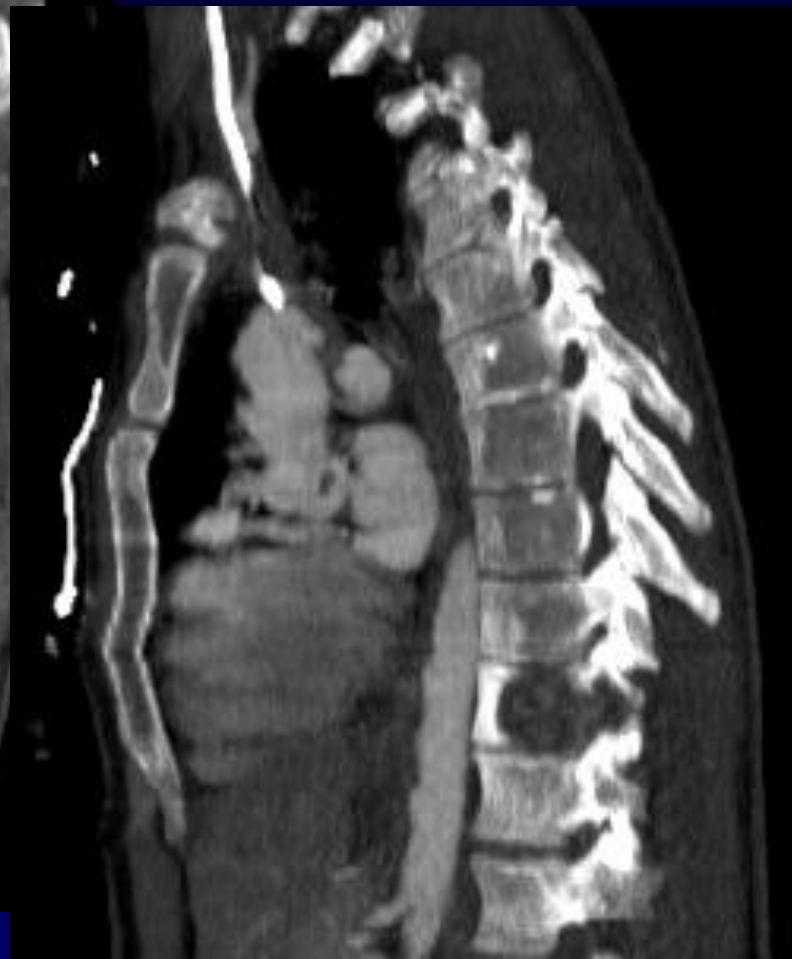

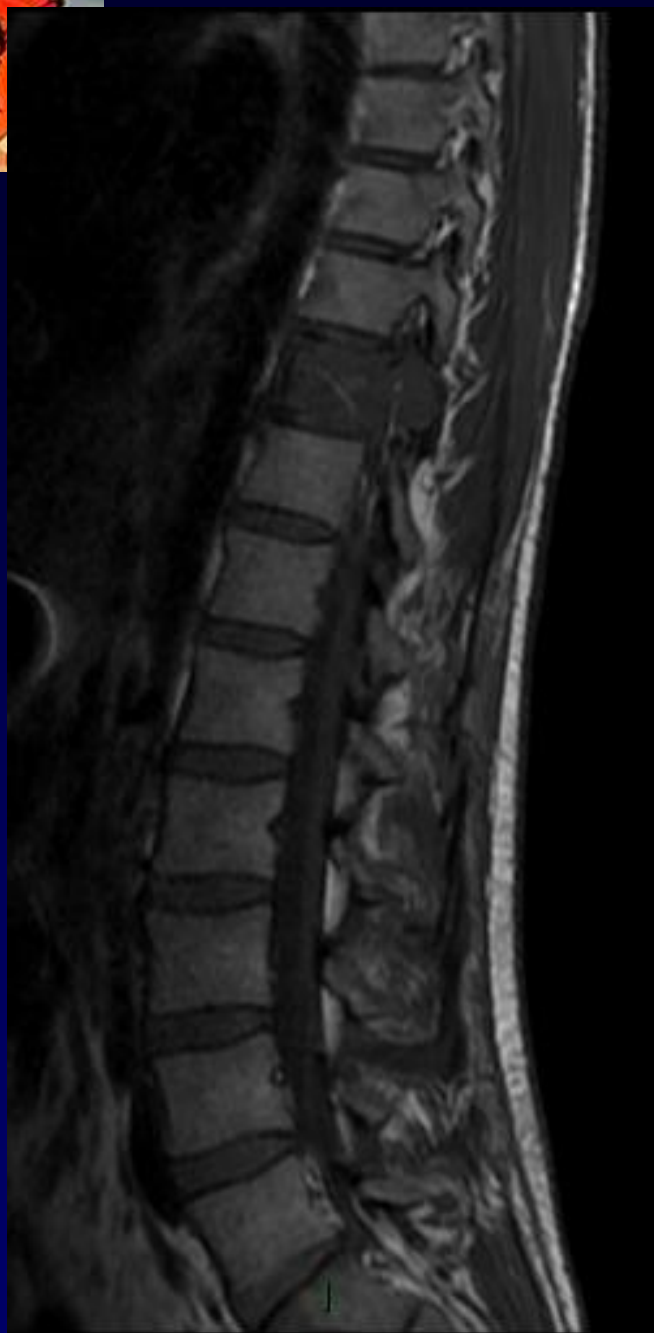

IRM

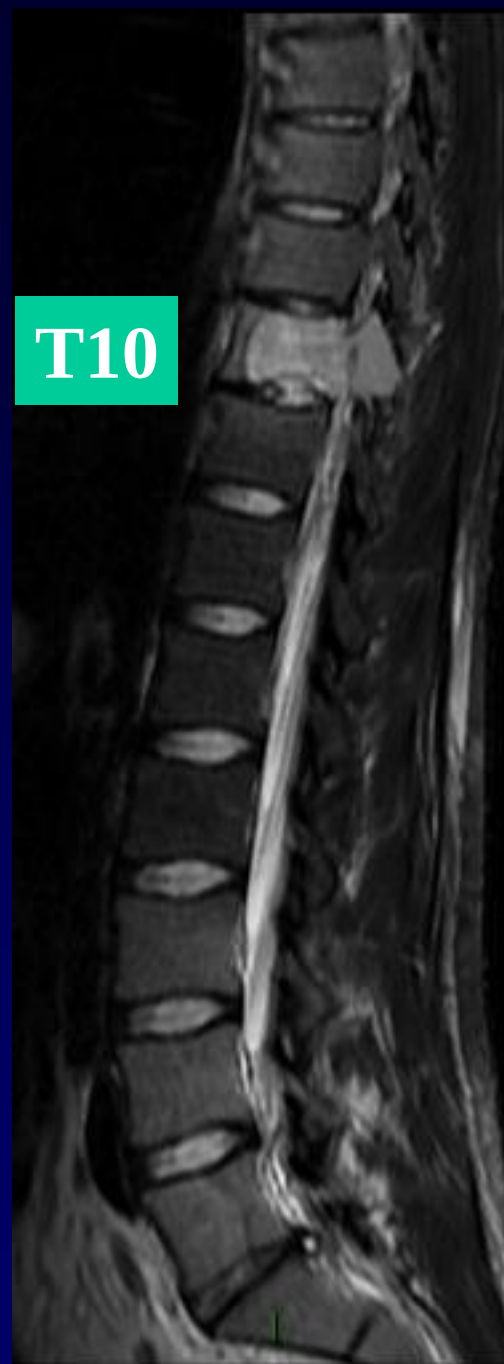

IRM



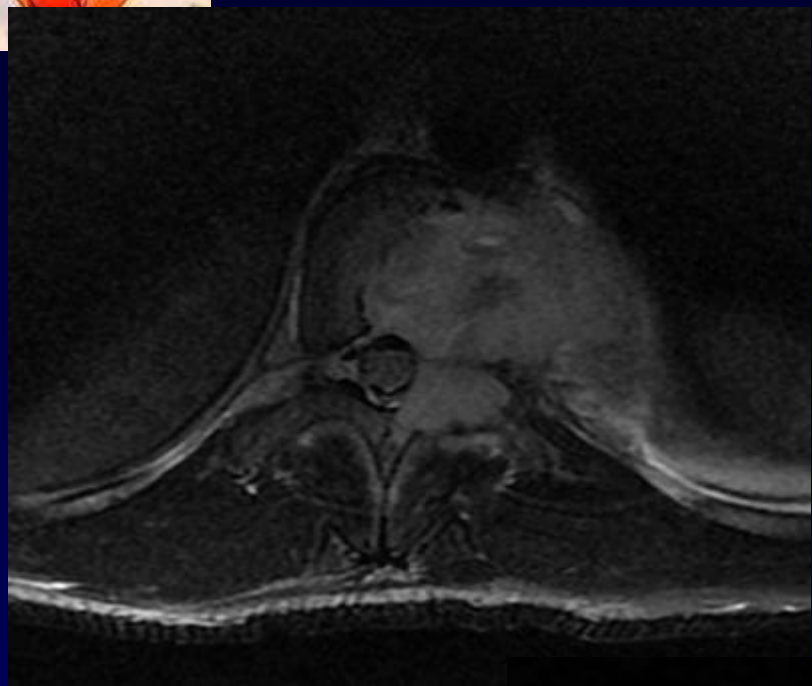

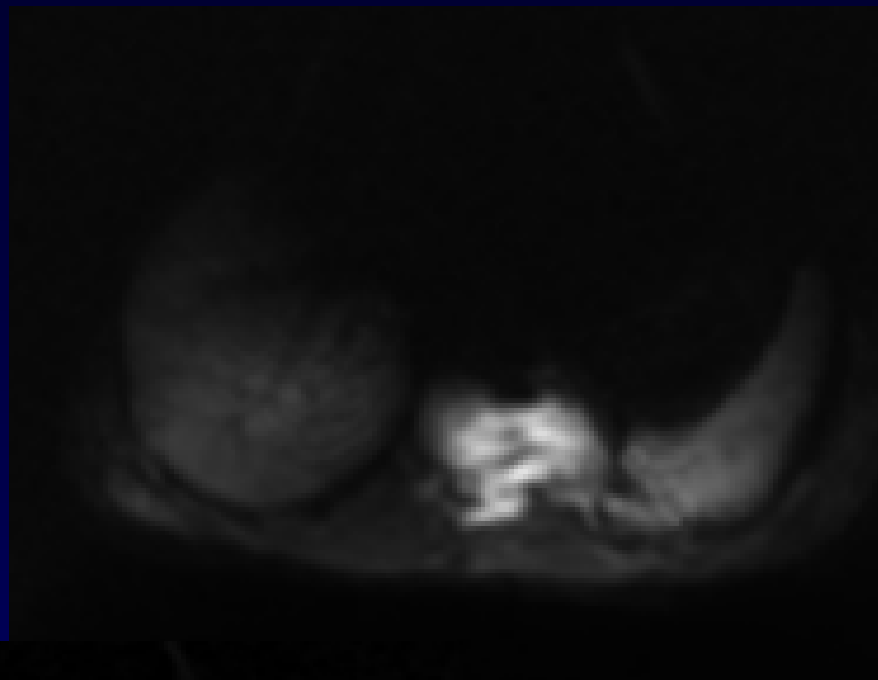

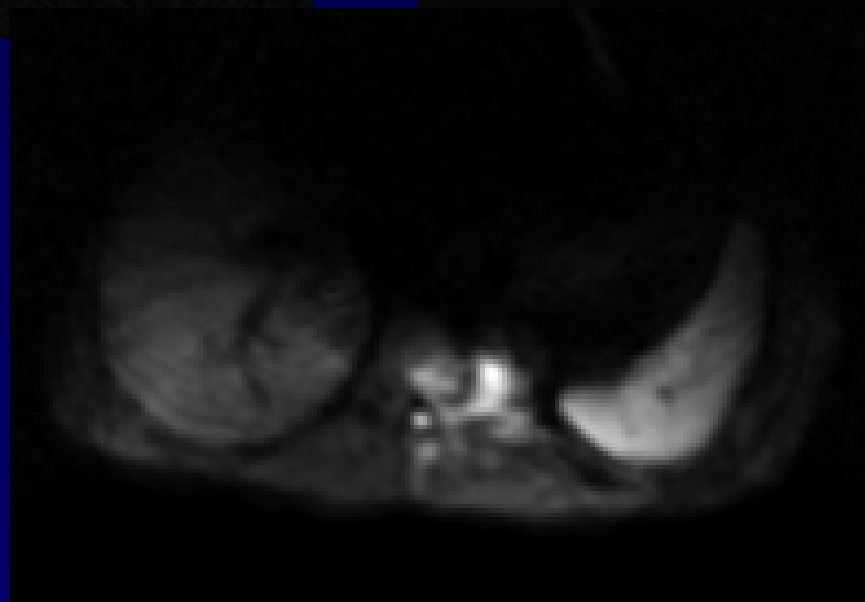

IRM IV+

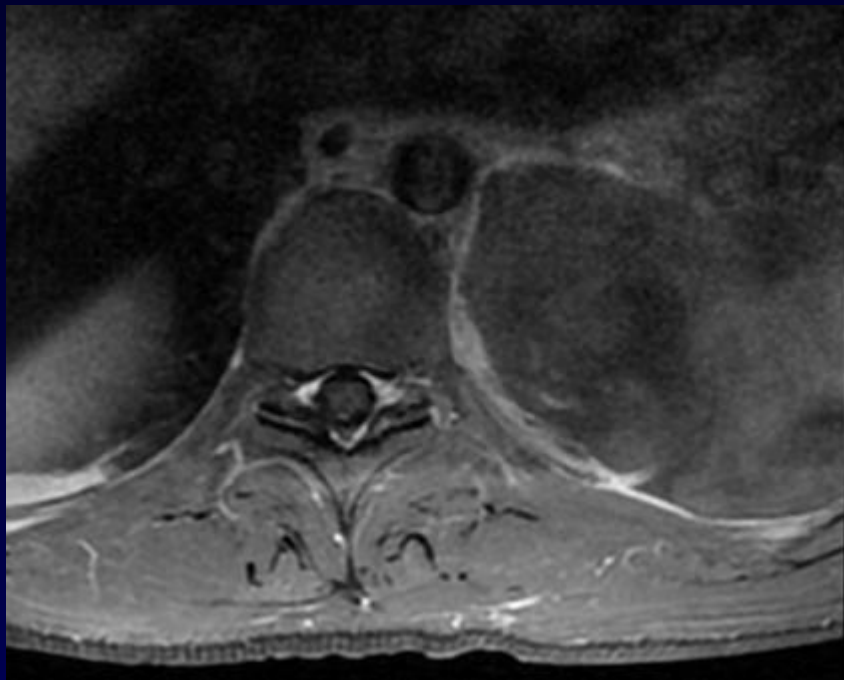

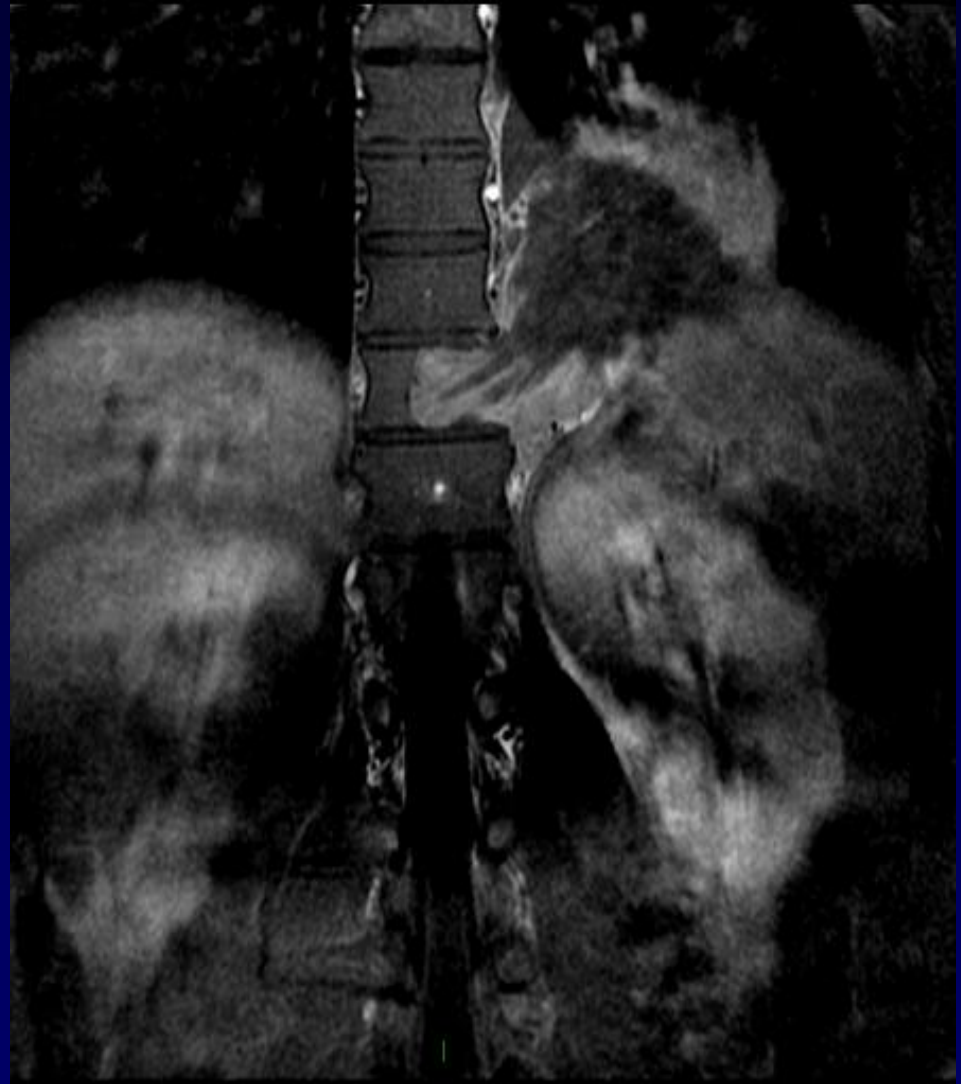

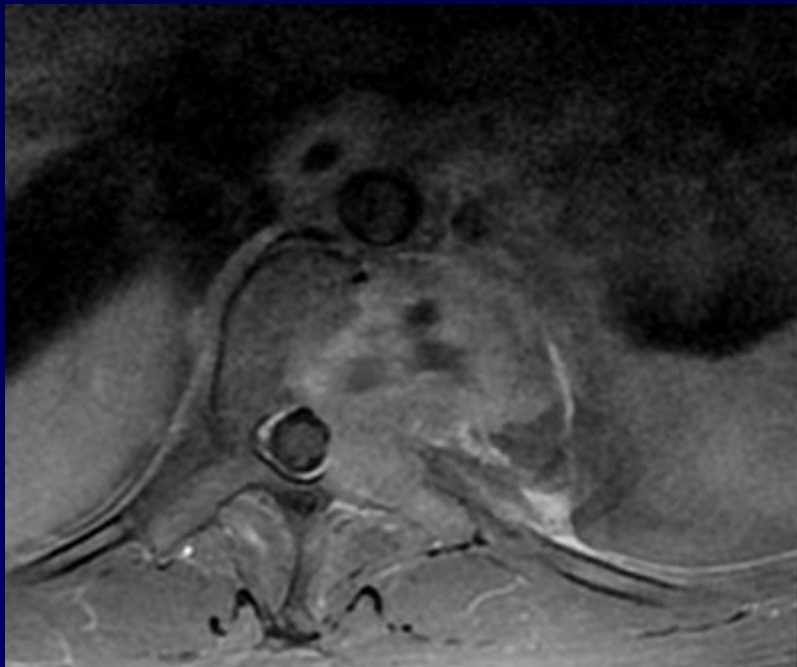

Artériographie

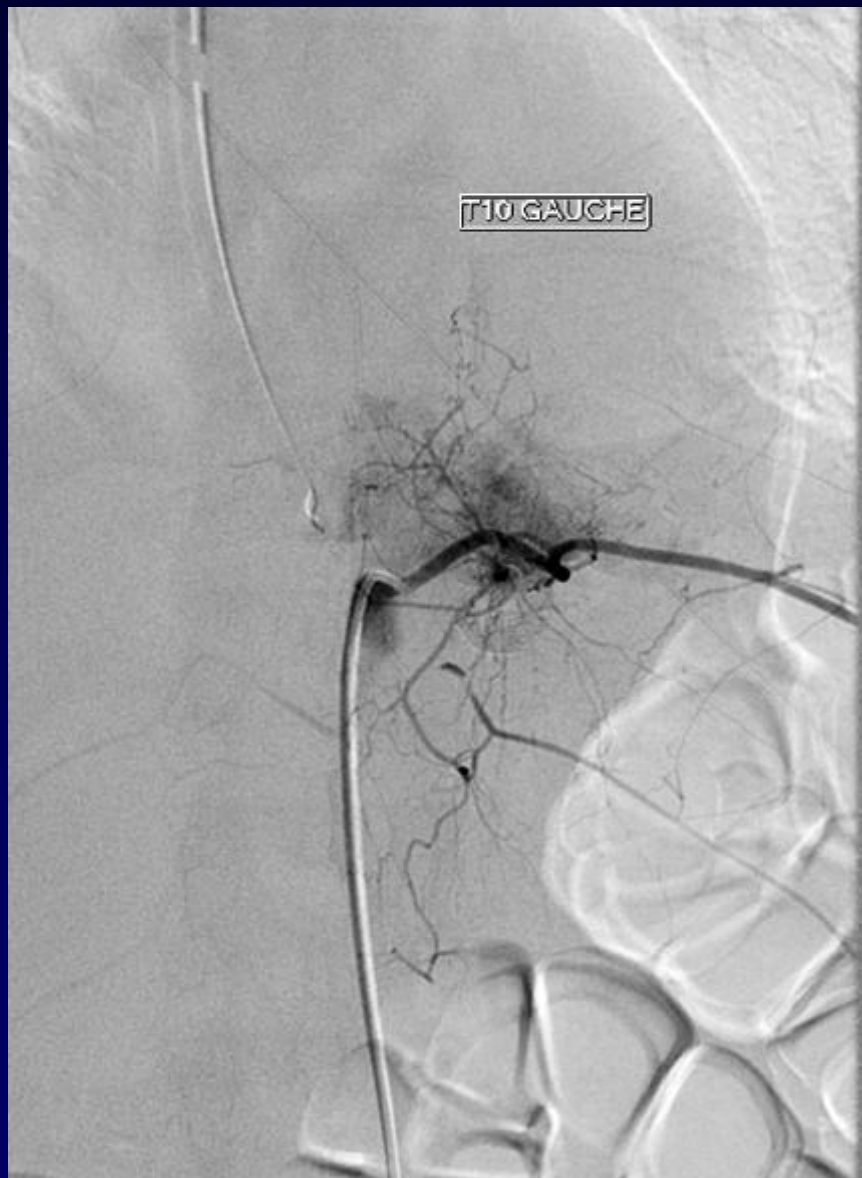

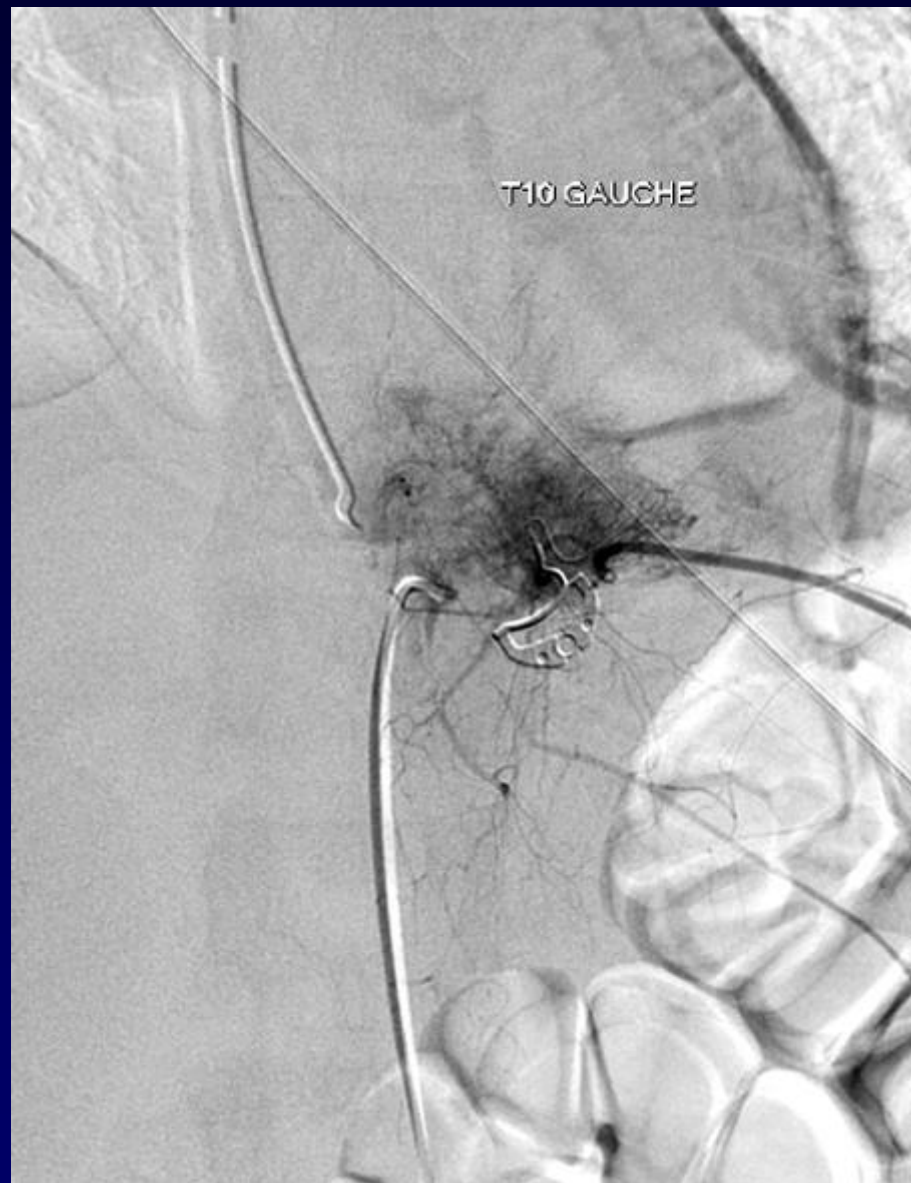

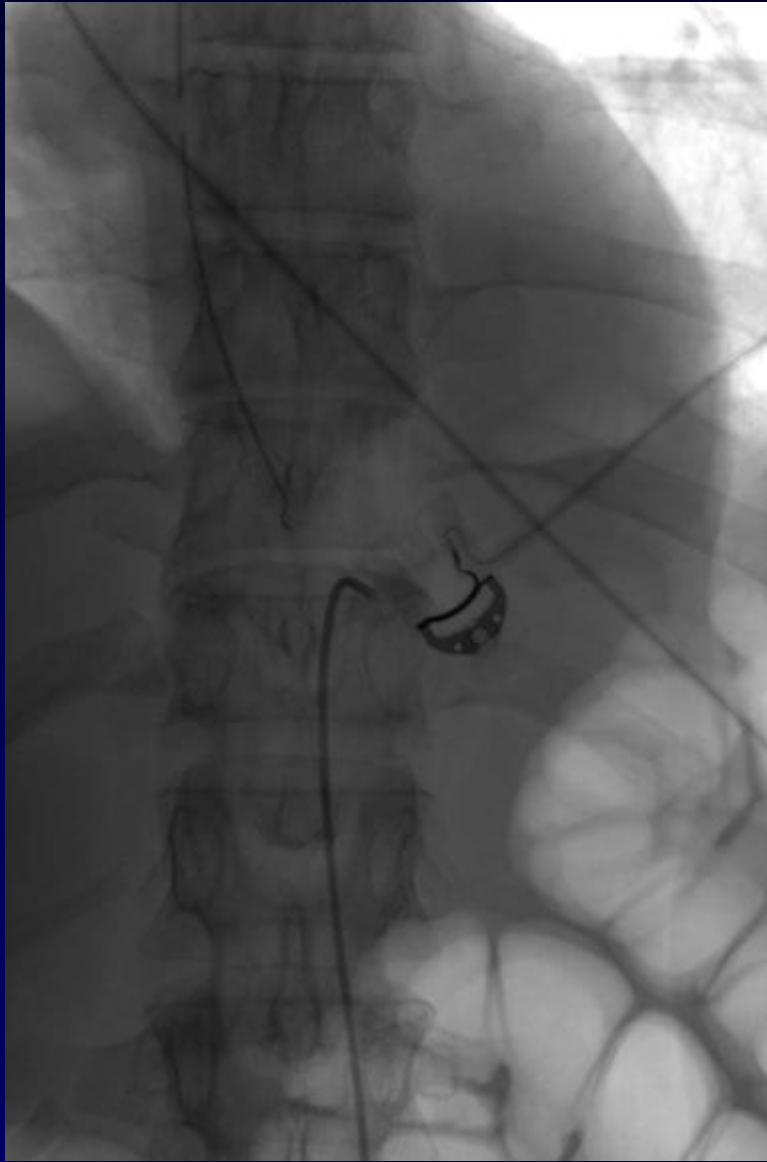

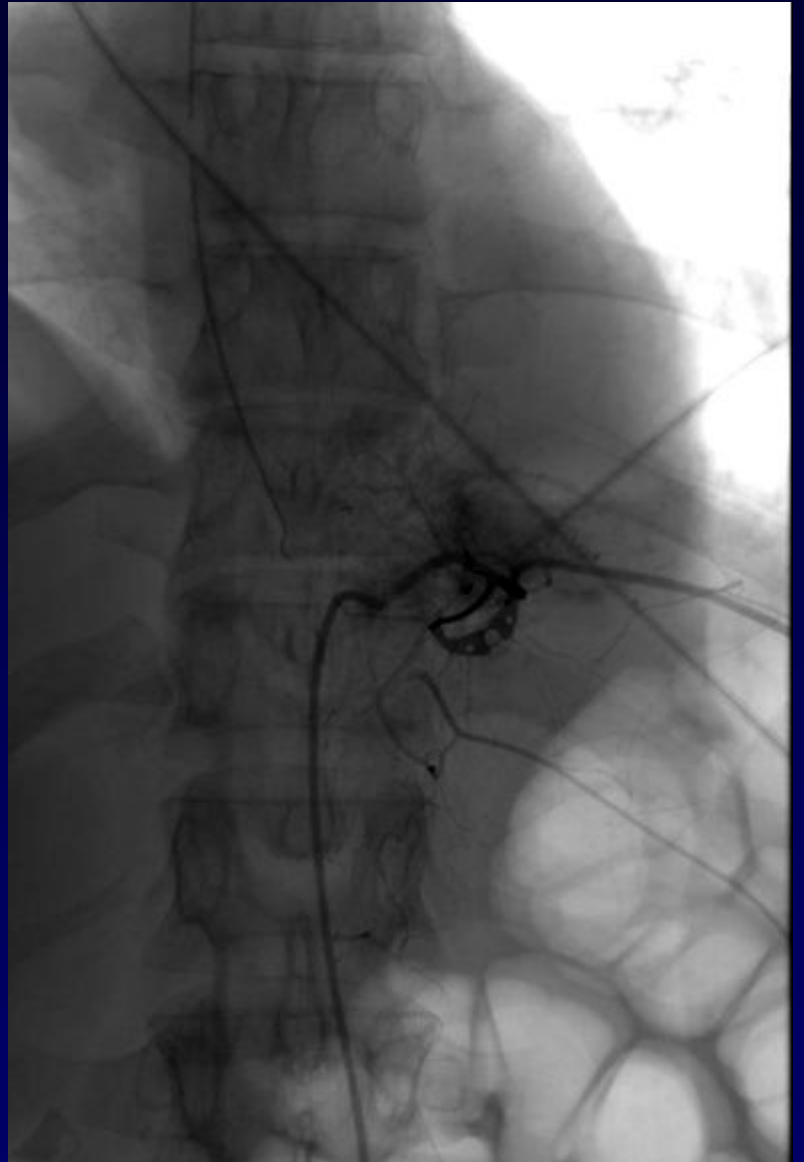

Artériographie : Embolisation



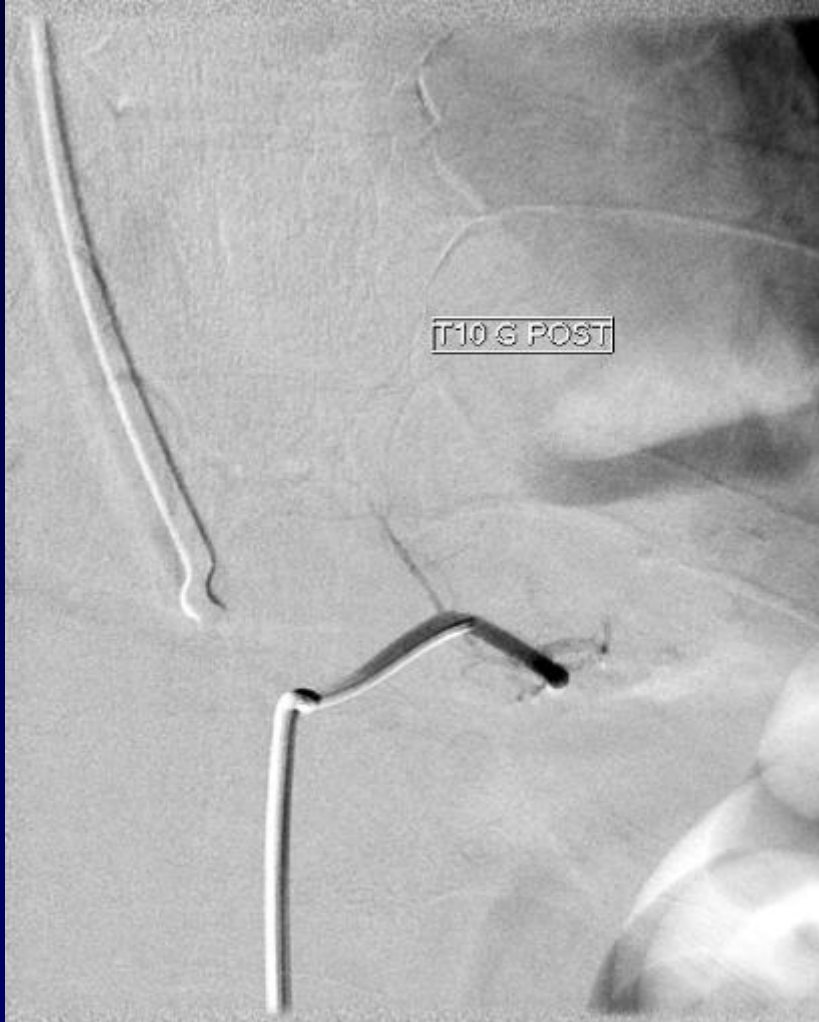

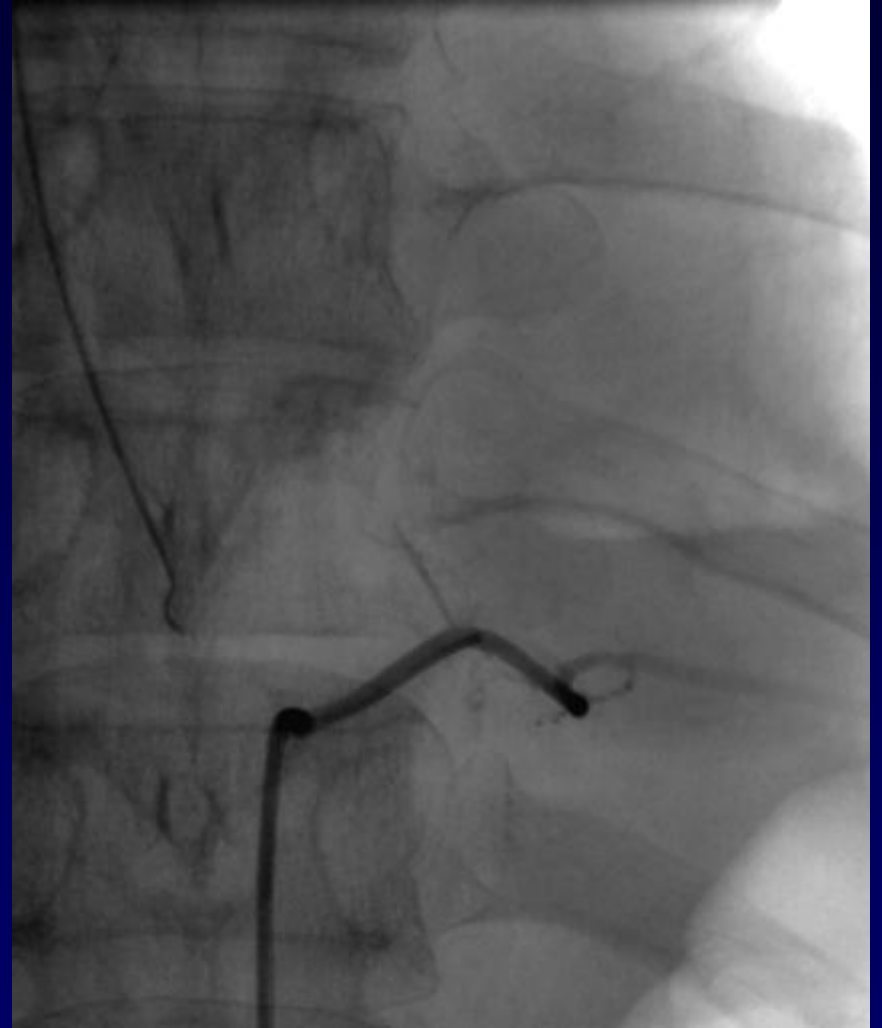

Artériographie : Artère médullaire



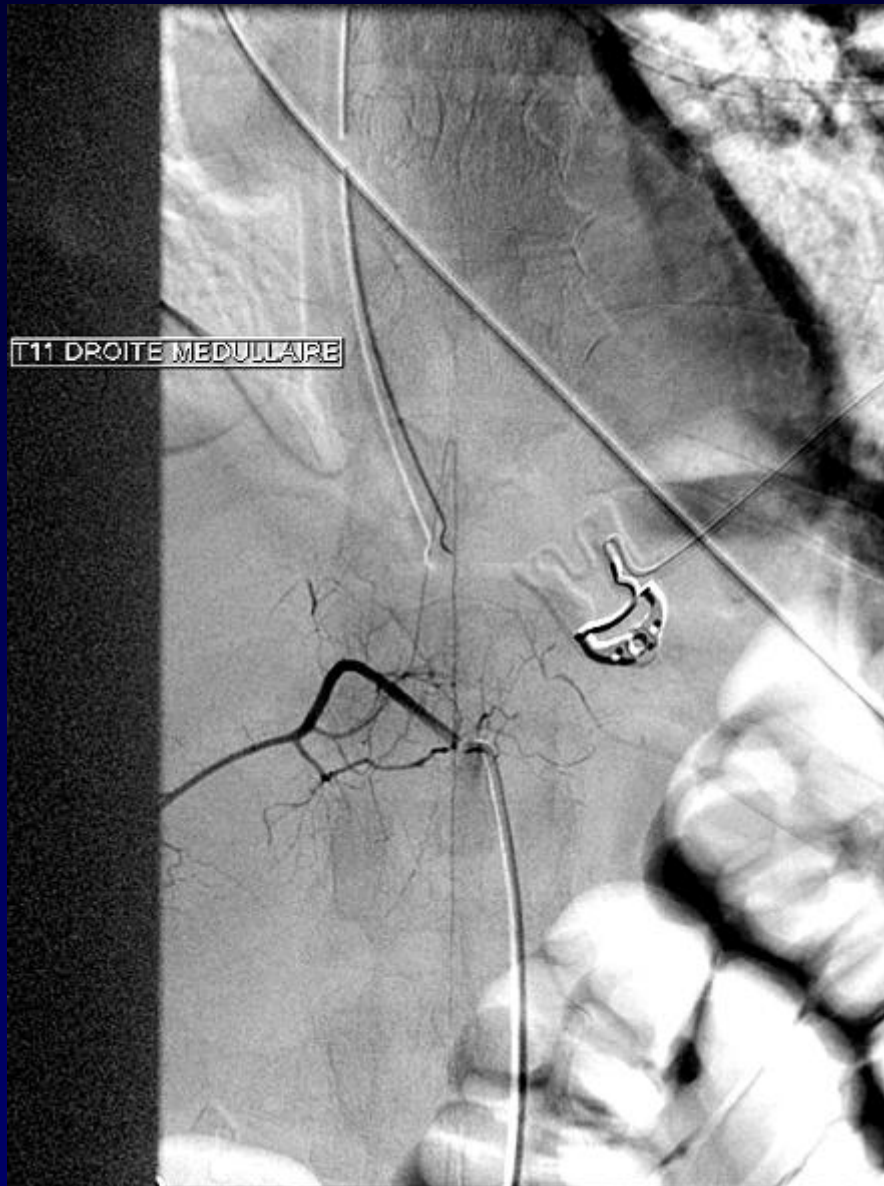

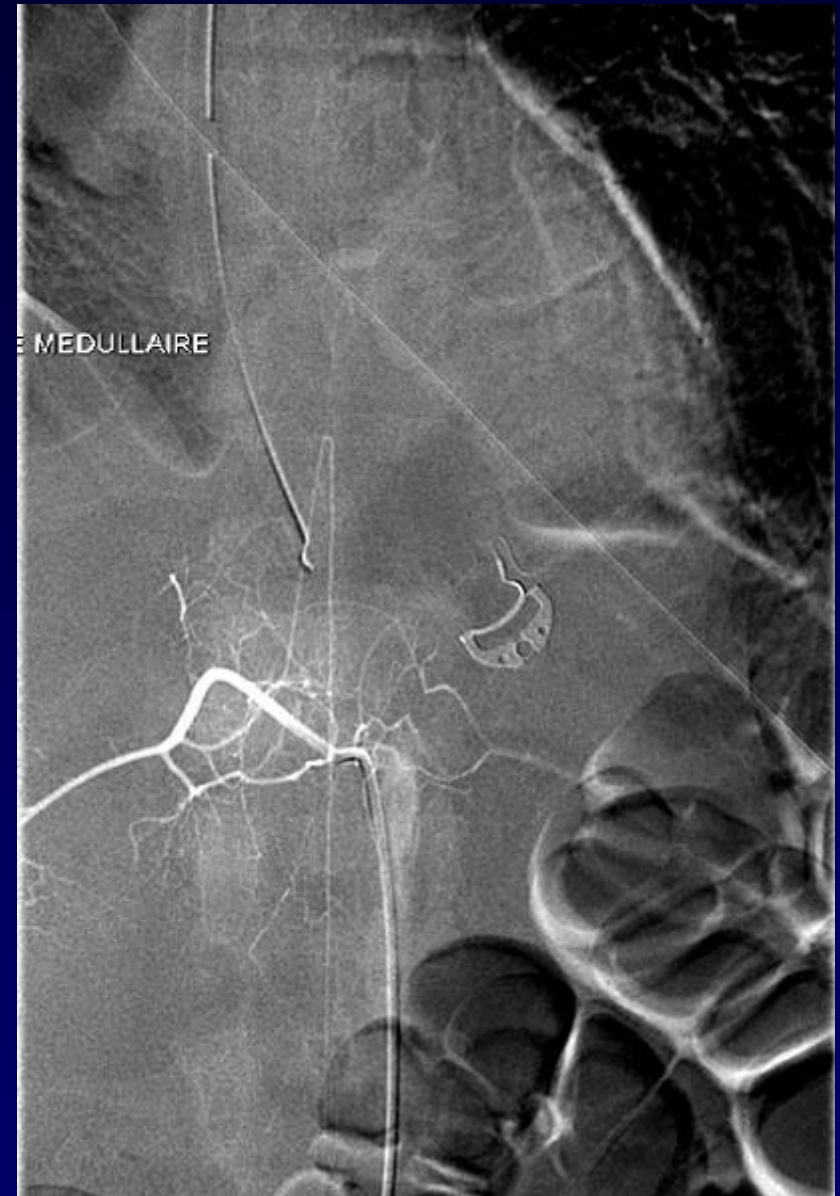

Artériographie
Artère médullaire



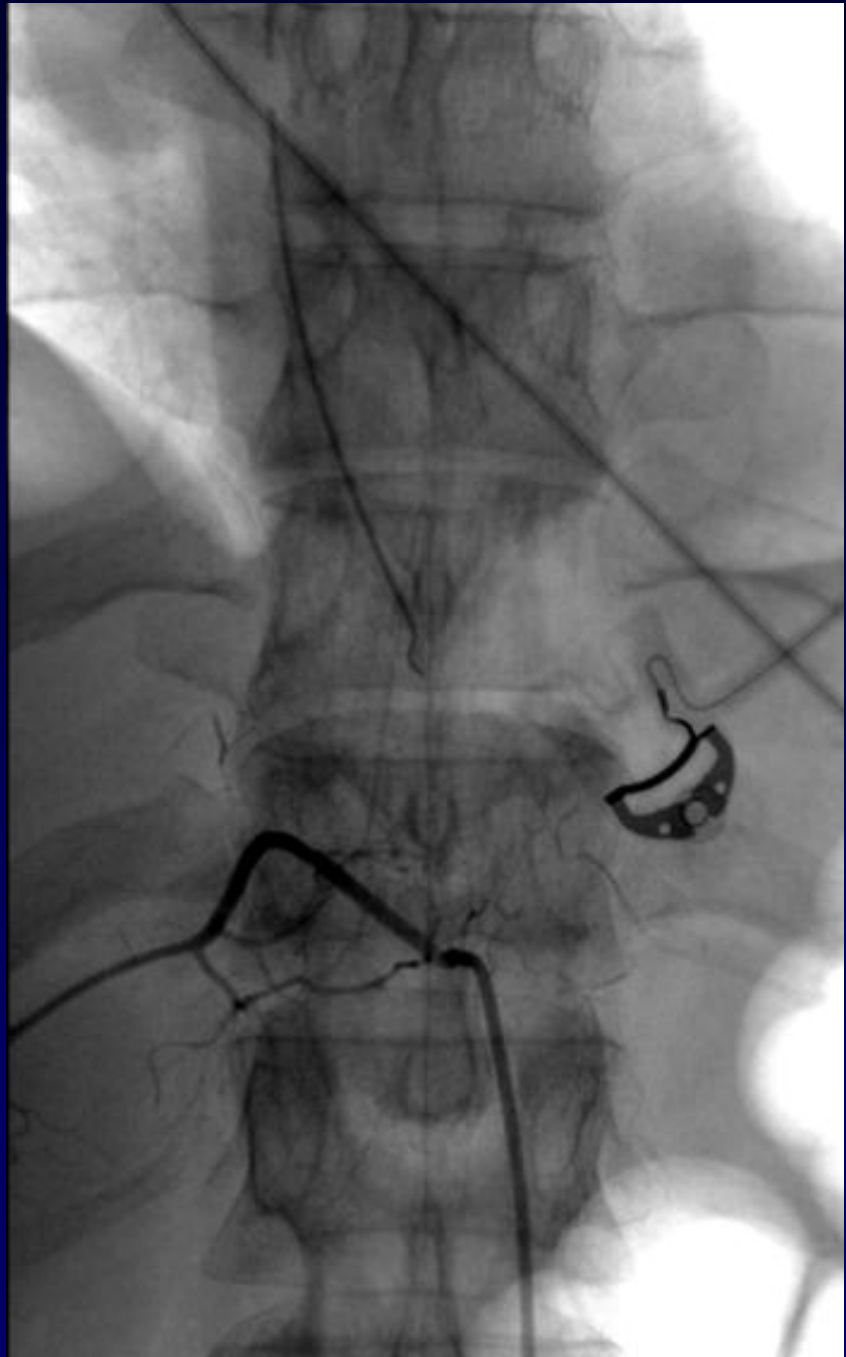

Biopsie sous TDM de la zone tissulaire



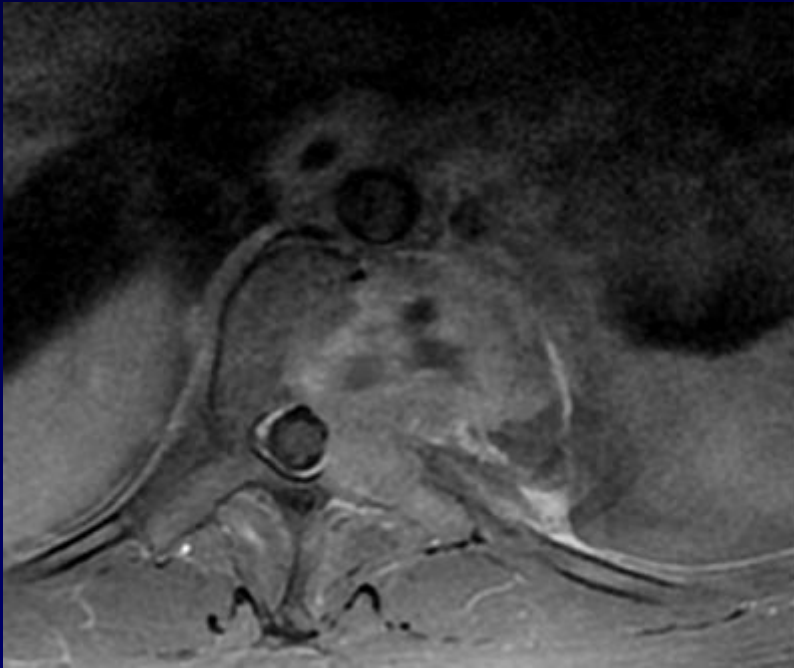

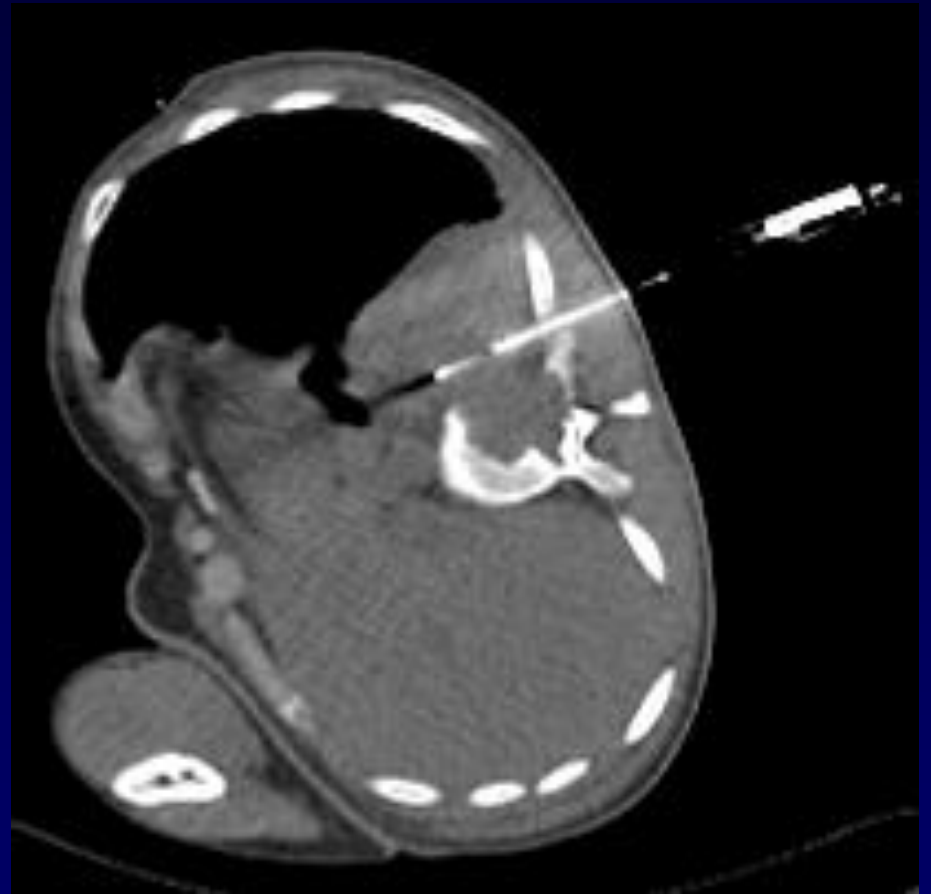

Diagnostic ?

Diagnostic - Traitement

Synovialosarcome monophasique indifférencié

- Corset
- Chimiothérapie néo-adjuvante
- Chirurgie

Bibliographie

Synovial sarcoma of the spine: A report of three cases and review of the literature

Ross C. Puffer, David J. Daniels,¹ Caterina Giannini,² Mark A. Pichelmann,¹ Peter S. Rose,³ and Michelle J. Clarke¹

Surg Neurol Int. 2011; 2: 18